



PRESENTING CLINICAL SIGNS

DATE History: Litter mate diagnosed with early HCM/UCM. Asymptomatic.

ECHOCARDIOGRAPHIC FINDINGS

7/12/22 2D, M-mode, and color Doppler study.

PERFORMED BY:

Dr. Meredith Swart

INTERPRETED BY

Keith Blass, DVM,
MS, DACVIM
(Cardiology)

Left atrial size is normal. The mitral valve appears normal. Left ventricular wall thickness is normal. Left ventricular internal dimensions are normal. Left ventricular systolic function is hyperdynamic. The aorta and aortic valve appear normal. Right atrial and right ventricular dimensions are normal. The tricuspid valve appears normal. The pulmonary artery and pulmonic valve appear normal. No shunting lesions are visualized. No pericardial effusion or cardiac masses are seen.

IVSd – 5.0 mm
LVPWd – 5.0 mm
LVIDd – 12.5 mm
LVIDs – 5.3 mm
FS – 57.6%

PATIENT

Tigger Jimenez

ASSESSMENT/RECOMMENDATIONS

This examination demonstrates no evidence of structural heart disease.

SPECIES

Feline

No therapy is recommended based on this exam.

A recheck echocardiogram is recommended if new physical exam and/or clinical abnormalities suggestive of cardiac dysfunction develop.

BREED

DLH

SEX

MN

AGE

14 y



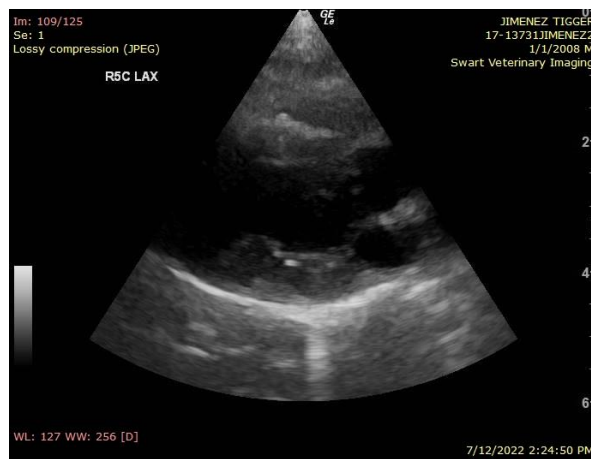

WEIGHT

12.6 lb

HOSPITAL NAME

Swart Veterinary
Imaging

The information and recommendations provided are based on the images presented by the referring veterinarian. No evaluation can be communicated regarding pathology that was not visible in the image/video clips provided.

REFERRING VET

Dr. Swart

Thank you for this referral. If the clinical or image interpretation does not parallel your findings or if I can be of any further assistance please contact me.



DATE

7/12/22

Keith Blass, DVM, MS, DACVIM (Cardiology)
KeithBlass@gmail.com
631-804-5754

PERFORMED BY:

Dr. Meredith Swart

INTERPRETED BY

Keith Blass, DVM,
MS, DACVIM
(Cardiology)

PATIENT

Tigger Jimenez

SPECIES

Feline

BREED

DLH

SEX

MN

AGE

14 y

WEIGHT

12.6 lb

HOSPITAL NAME

Swart Veterinary
Imaging

REFERRING VET

Dr. Swart